

TESTICULAR GERM CELL TUMORS: TUMOR GRADE CO-RELATION WITH TNS STAGES AND REMOTE METASTASIS

Serhii M. Potapov, Nataliia I. Horhol, Daria I. Halata, Oksana M. Pliten

Kharkiv National Medical University, Department of Pathological Anatomy,
Kharkiv, 61022, Ukraine

Abstract

The performed analysis, based on the examination of pathologists' reports and medical case histories of the patients of Kharkiv regional clinical center of urology and nephrology named after Shapovalov V.I., for the period covering years 1998-2017, is devoted to the investigation of correlation between the degree of tumorous lesion of the testes and categories of pTNM classification in patients with TGCT. According to the obtained data, there are significant differences between the different histological types of the TGCT. It is concluded that the most aggressive TGCT is embryonic cancer and yolk sac tumor, postpubertal-type; the least aggressive of all is seminoma and teratoma, postpubertal-type; the mixed TGCT hold an intermediate position.

Key words: testicular germ cell tumors, clinical and pathologic characteristics, pTNM classification.

Testicular tumors are most commonly found among white men, who live in industrially advanced countries, within the period from puberty up to the age of 40, and they equal up to, approximately, 1% out of all the male neoplasms [1-5]. At that, testicular germ cell tumors (TGCT) amount to more than 90% of all the seminal glands' neoplasms [6, 7].

During the past 40 years TGCT sickness rate rose up worldwide, specifically, in North and South America, as well as in northern European countries [1, 8-12].

In 2017, TGCT sickness rate in Ukraine amounted to 2.6 cases per 100.000 population, and in men, aged from 25 to 44, it reached 4.6 cases per 100.000 population [13].

Objectives: to study the TGCT tumorous lesion grade co-relation with TNS stages and remote metastasis.

Material and methods of study. In the furtherance of this goal, morphological examination of surgically removed seminal gland was carried out and analysis of medical case histories of 301 patients with different types of TGCT was made. These patients were examined and treated in Kharkiv Regional Clinical Centre of Urology and Nephrology named after Shapoval V.I. The investigation covered period from 1998 to 2017.

Morphological examination included macro- and microscopic description, which specified the volume of the testis and the tumor affecting it, the percentage of the tumorous lesion; it also stated absence or presence of invasion into blood and lymphatic vessels, invasion in epididymis and testicular membranes, spermatic cord and scrotum.

All the observations were classified depending on type of histological structure and in accordance with WHO classification and pathological pTNM classification (Table 1, 2) [14], which is highly important, as the precise diagnosis and staging, which is made in compliance with the advanced science, are fundamental.

Table 1.

Analyzed TGCT (according to pathological pTNM classification, 2016)

pT – Primary tumor		Number / percentage of cases
pT _x	Primary tumor cannot be assessed	0 (0.00 %)
pT ₀	No evidence of primary tumor (e.g. histological scar in testis)	0 (0.00 %)
pT _{is}	Germ cell neoplasia in situ	0 (0.00 %)
pT ₁	Tumor limited to testis and epididymis, without vascular / lymphatic invasion; tumor may invade tunica albuginea but not tunica vaginalis	167 (55.5%)
pT ₂	Tumor limited to testis and epididymis with vascular / lymphatic invasion, or tumor extending through tunica albuginea with involvement of tunica vaginalis	94 (31.2%)
pT ₃	Tumor invades spermatic cord, with or without vascular / lymphatic invasion	38 (12.6%)
pT ₄	Tumor invades scrotum, with or without vascular / lymphatic invasion	2 (0.7 %)
pN – Regional lymph nodes		
pN _x	Regional lymph nodes cannot be assessed	0 (0.00 %)
pN ₀	No regional lymph node metastasis	195 (64.8%)
pN ₁	Metastasis in ≤ 5 lymph nodes, all ≤ 2 cm in greatest dimension	37 (12.3%)
pN ₂	Metastasis in ≤ 5 lymph nodes, > 2 cm but ≤ 5 cm in greatest dimension; or in > 5 lymph nodes, all ≤ 5 cm in greatest dimension; or evidence of extranodal extension of tumor	41 (13.6%)
pN ₃	Metastasis in lymph node(s) > 5 cm in greatest dimension	28 (9.3 %)

S – Serum tumor markers		
S _x	Serum marker studies not available or not performed	24 (8.0 %)
S ₀	Serum marker study levels within normal limits	162 (53.8%)
S ₁	LDH <1,5 × ULN and βhCG (mIU/mL) < 5000 and AFP (ng/ml) < 1000	113 (37.5%)
S ₂	LDH = 1,5-10 × ULN or βhCG (mIU/mL) = 5000-50000 or AFP (нг / мл) = 1000-10000	2 (0.7 %)
S ₃	LDH > 10 × ULN or βhCG (mIU/mL) > 50000 or AFP (ng/ml) > 10000	0 (0.00 %)

Table 2.

Analyzed TGCT (according to WHO classification of tumors of the testis, 2016)

Germ cell tumors derived from germ cell neoplasia in situ	Code	Number / percentage of cases
<i>Non-invasive germ cell neoplasia</i>		
Germ cell neoplasia in situ	9064/2	0 (0.00 %)
Specific forms of intratubular germ cell neoplasia		0 (0.00 %)
<i>Tumors of a single histological type (pure forms)</i>		
Seminoma	9061/3	135 (44.9 %)
Seminoma with syncytiotrophoblast cells		15 (5.0 %)
<i>Non-seminomatous germ cell tumors</i>		
Embryonal carcinoma	9070/3	34 (11.3 %)
Yolk sac tumor, postpubertal-type	9071/3	12 (4.0 %)
<i>Trophoblastic tumors</i>		
Choriocarcinoma	9100/3	1 (0.3 %)
<i>Non-choriocarcinomatous trophoblastic tumors</i>		
Placental site trophoblastic tumor	9104/1	0 (0.00 %)
Epithelioid trophoblastic tumor	9105/3	0 (0.00 %)
Cystic trophoblastic tumor		0 (0.00 %)
Teratoma, postpubertal-type	9080/3	9 (3.0 %)
Teratoma with somatic-type malignancy	9084/3	2 (0.7 %)
<i>Non-seminomatous germ cell tumors of more than one histological type</i>		
Mixed germ cell tumors	9085/3	88 (29.2 %)
<i>Germ cell tumors of unknown type</i>		
Regressed germ cell tumors	9080/1	
Germ cell tumors unrelated to germ cell neoplasia in situ		
Spermatocytic tumor	9063/3	3 (1.0 %)
Teratoma, prepubertal-type	9084/0	2 (0.7 %)
Dermoid cyst		1 (0.3 %)
Epidermoid cyst		1 (0.3 %)
Well-differentiated neuroendocrine tumor (monodermal teratoma)	8240/3	0 (0.00 %)
Mixed teratoma and yolk sac tumor, prepubertal-type	9085/3	0 (0.00 %)
Yolk sac tumor, prepubertal-type	9071/3	0 (0.00 %)

Category pT

The pT stages' grouping of all the analyzed TGCT according to the degree of incidence, presented in Diagram 1, demonstrates progressive decrease in the number of cases at each subsequent stage.

Therefore, it can be stated with complete certainty, that pT₁ stage is the one, which is the most frequently observed in all the analyzed TGCT; and it constitutes more than half of all the cases (55.48 %). The incidence rate of pT₂ stage presented 31.23 %, which is twice as less than the incidence rate of pT₁ stage. As to pT₃ stages of TGCT, they were observed only in 12.62 % of patients, which is more than 4 and 2 times less than in patients with pT₁ and pT₂ stages correspondingly. Concerning pT₄ stage, it was observed in less than 0.66 % of all the cases observed.

Diagram 1.

Grouping of analyzed TGCT according to the degree of incidence



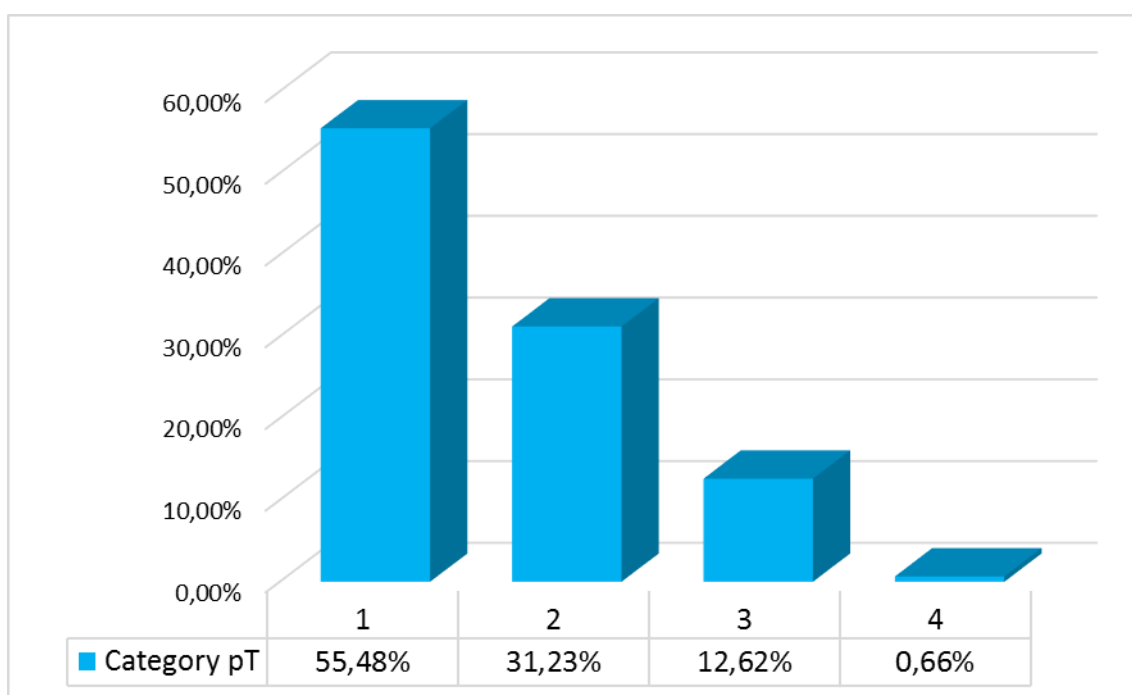

At that, with the increase of the number of pT stages, the number of patients with 0-50 % of tumorous lesion progressively decreased from 26.35 % to 0.00 %, as well as the number of patients with 50-100 % and 90-100 % of tumorous lesion, increased from 73.65 % to 100 % and from 35.93 % to 100 %, correspondingly (Diagram 2).

Diagram 2.

Frequency of pT categories depending on the degree of tumorous lesion



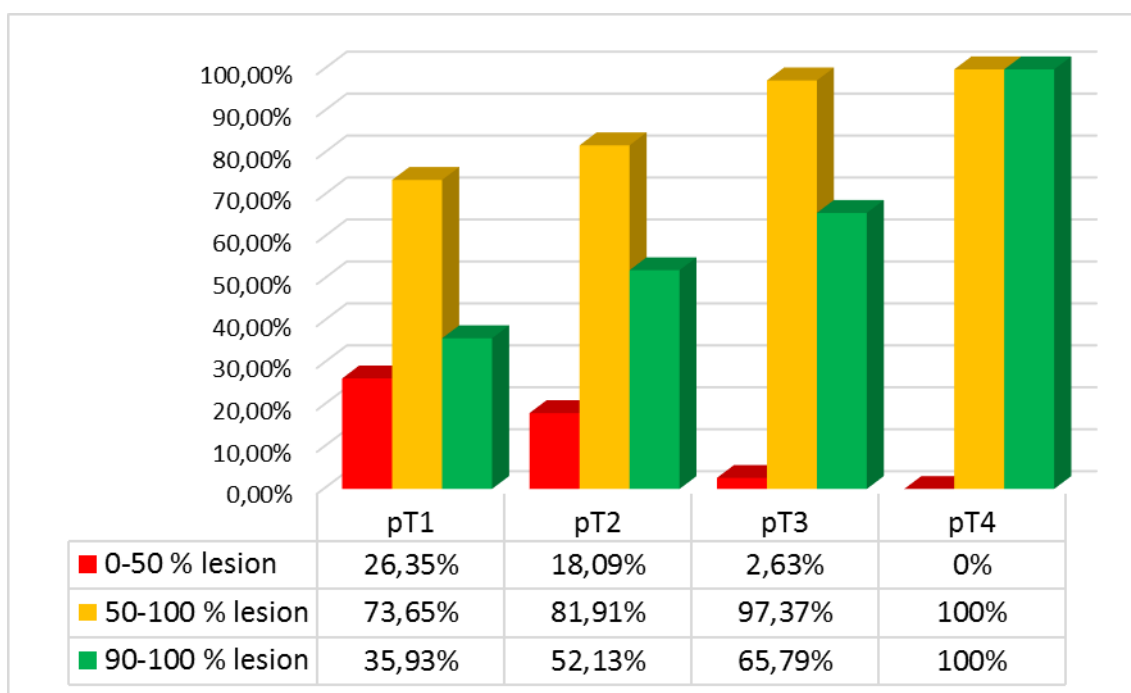

It also comes under notice that, even being in the low pT₁ tumor stage, the number of patients with 50-100% testicular tumorous lesion, occurred 2.8 times more than that of 0-50 % of tumorous lesion. This confirms that, by the time of operative intervention, as a whole, the considerable tumorous lesion grade was quite typical for the observed TGCT.

Diagram 3 presents the percentage rate of tumorous lesion of testis in different pT stages. Consequently, the estimated average of TGCT tumorous lesion grade in pT₁ stage amounted to 70.41 ± 3.53 %, which, statistically, did not differ from the general estimated average (76.06 ± 2.46 %); though, a noticeable tendency to its decrease was noted ($t=1.31$). Tumorous lesion grade of testis in pT₂ stage made 80.20 ± 4.11 %, which, statistically, did not differ from this figure in pT₁ stage, though the tendency to rate increase is rather strong ($t=1.81$). The percentage rate of tumorous lesion in pT₃ stage amounted to 89.35 ± 5.00 %, it was, statistically, ($p < 0.01$), higher than this figure in stage pT₁, and had a tendency to increase ($t=1.41$), relating to stage pT₂. And, as it has been stated above, pT₄ stage in the analyzed TGCT was observed only in 0.66 % of the all investigated cases, and, at that, all of them presented total tumorous lesion. Therefore, as pT stages grew, the testicular tumorous lesion grade grew as well. And it is well-known that advanced malignancy stages correlate with a bad prognosis [16].

In accordance with WHO pathological pTNS classification, pT₁ stage includes tumors which damage only testis and epididymis, not including blood and lymphatic vessels'

invasion, at that, the tumor may invade tunica albuginea but not the vaginal tunic (Table 2). That is, the tumors which relate to this stage are less aggressive. In seminoma and teratoma, postpubertal-type the amount of pT₁ stage tumors was the most numerous and made 67.33 % and 88.89 % correspondingly; with embryonal carcinoma pT₁ stage was less registered – 20.59 %. Intermediate data values of the incidence rate in low pT₁ stage relate to mixed TGCT and yolk sac tumor, postpubertal-type – 48.86 % and 41.67 % correspondingly (table 3).

Diagram 3.

Percentage rate of tumorous lesion of testis in different pT categories



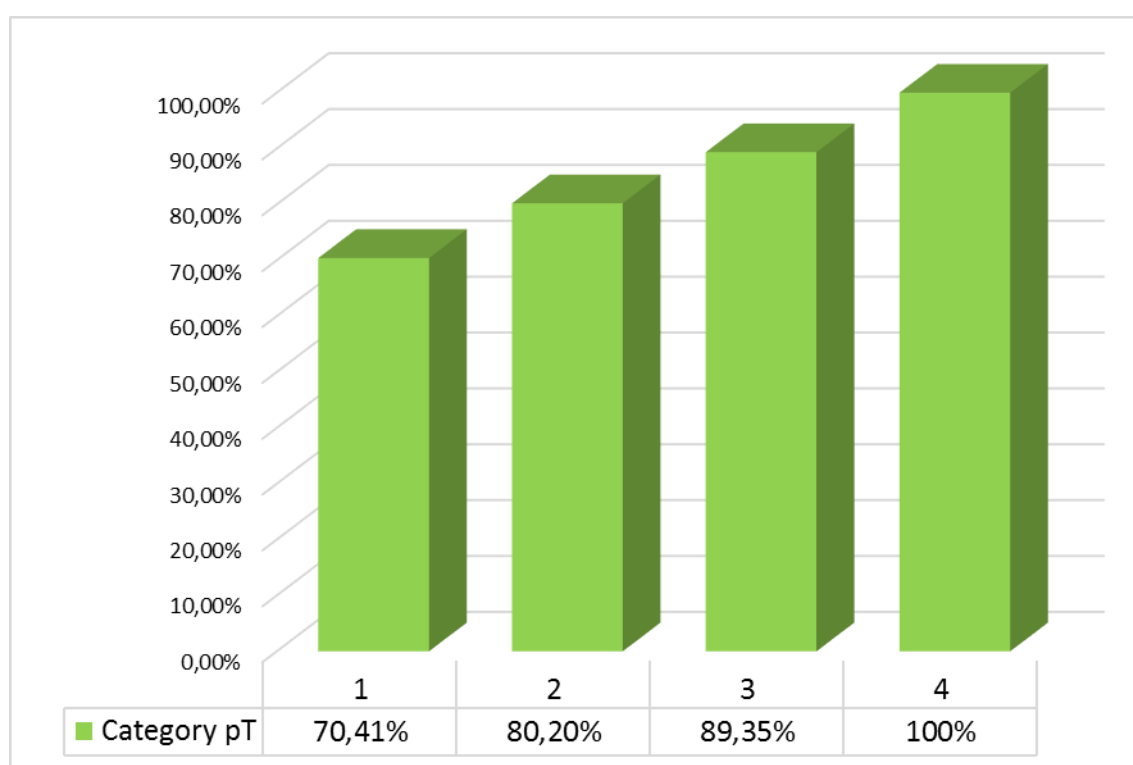

The study of the testicular lesion rate in each group of the analyzed TGCT showed that in pT₁ stage the 0-50% lesion was observed least often and, as a result, 50-100 % damage was the most frequent with yolk sac tumor, postpubertal-type and seminoma (20.00 % and 80.00 %; and 20.79 % and 79.21 % of cases correspondingly). 0-50 % tumorous lesion was registered more often with embryonal carcinoma and teratoma, postpubertal-type (42.86 % and 37.50 %). As to 90-100% lesion, it was found more often with yolk sac tumor, postpubertal-type and seminoma (60.00 % and 44.55 % of the patients correspondingly) and more rare with mixed TGCT and embryonal carcinoma (18.60 % and 28.57 % correspondingly). Therefore, the type of tumor, with almost the biggest testicular tumorous lesion grade (seminoma), showed high indices, relating to low pT₁ tumor stage; and, vice

versa, the type of tumor, which was less often presented in pT₁ stage (embryonal carcinoma), is characterized with a low level of testicular lesion (Table 3).

Table 3.

Distribution of TGCT depending on pT categories and tumorous lesion level

TGCT	pT category	Tumorous lesion level									
		0-90 %		90-100 %		0-50 %		50-100 %		Всього	
		Absolute value	Percentage value	Absolute value	Percentage value	Absolute value	Percentage value	Absolute value	Percentage value	Absolute value	Percentage value
Seminoma	T ₁	56	55.45	45	44.55	21	20.79	80	79.21	101	67.33
	T ₂	12	37.50	20	62.50	3	9.38	29	90.63	32	21.33
	T ₃	6	37.50	10	62.50	0	0.00	16	100.0	16	10.67
	T ₄	0	0.00	1	100.0	0	0.00	1	100.0	1	0.67
Embryonal carcinoma	T ₁	5	71.43	2	28.57	3	42.86	4	57.14	7	20.59
	T ₂	10	71.43	4	28.57	8	57.14	6	42.86	14	41.18
	T ₃	5	38.46	8	61.54	1	7.69	12	92.31	13	38.24
	T ₄	0	0.00	0	0.00	0	0.00	0	0.00	0	0.00
Yolk sac tumor, postpubertal-type	T ₁	2	40.00	3	60.00	1	20.00	4	80.00	5	41.67
	T ₂	2	40.00	3	60.00	2	40.00	3	60.00	5	41.67
	T ₃	1	50.00	1	50.00	0	0.00	2	100.0	2	16.67
	T ₄	0	0.00	0	0.00	0	0.00	0	0.00	0	0.00
Teratoma, postpubertal-type	T ₁	6	75.00	2	25.00	3	37.50	5	62.50	8	88.89
	T ₂	1	100.0	0	0.00	0	0.00	1	100.0	1	11.11
	T ₃	0	0.00	0	0.00	0	0.00	0	0.00	0	0.00
	T ₄	0	0.00	0	0.00	0	0.00	0	0.00	0	0.00
Spermatocytic tumor	T ₁	0	0.00	0	0.00	0	0.00	0	0.00	0	0.00
	T ₂	2	66.67	1	33.33	0	0.00	3	100.0	3	100.0
	T ₃	0	0.00	0	0.00	0	0.00	0	0.00	0	0.00
	T ₄	0	0.00	0	0.00	0	0.00	0	0.00	0	0.00
Teratoma with somatic-type malignancy	T ₁	0	0.00	0	0.00	0	0.00	0	0.00	0	0.00
	T ₂	1	100.0	0	0.00	0	0.00	1	100.0	1	50.00
	T ₃	0	0.00	1	100.0	0	0.00	1	100.0	1	50.00
	T ₄	0	0.00	0	0.00	0	0.00	0	0.00	0	0.00
Teratoma, prepubertal-type	T ₁	2	100.0	0	0.00	2	100.0	0	0.00	2	100.0
	T ₂	0	0.00	0	0.00	0	0.00	0	0.00	0	0.00
	T ₃	0	0.00	0	0.00	0	0.00	0	0.00	0	0.00
	T ₄	0	0.00	0	0.00	0	0.00	0	0.00	0	0.00
Choriocarcinoma	T ₁	1	100.0	0	0.00	0	0.00	1	100.0	1	100.0
	T ₂	0	0.00	0	0.00	0	0.00	0	0.00	0	0.00
	T ₃	0	0.00	0	0.00	0	0.00	0	0.00	0	0.00
	T ₄	0	0.00	0	0.00	0	0.00	0	0.00	0	0.00
Mixed TGCT	T ₁	35	81.40	8	18.60	14	32.56	29	67.44	43	48.86
	T ₂	17	44.74	21	55.26	4	10.53	34	89.47	38	43.18
	T ₃	1	16.67	5	83.33	0	0.00	6	100.0	6	6.82
	T ₄	0	0.00	1	100.0	0	0.00	1	100.0	1	1.14

Stage pT₂ differs from low tumor grade by the fact of presence of blood and/or lymphatic vessels' invasion or vaginal tunic lesion (Table 2). Thus, the tumors of this category are more aggressive and invasive. The highest percentage rate of pT₂ stage tumors was registered with mixed TGCT, yolk sac tumor, postpubertal-type and embryonal carcinoma – 43.18 %, 41.67 % and 41.18 % correspondingly; the least percentage rate – with teratoma, postpubertal-type and seminoma – 11.11 % and 21.33 %. In pT₂ stage, 50-100 % of tumorous lesion of the testis was more often registered with seminoma and mixed TGCT – 90.63 % and 89.47 %; 90-100 % – with seminoma, yolk sac tumor, postpubertal-type and mixed TGCT (62.50 %, 60.00 % and 55.26 % correspondingly). Minimum rate of 50-100 % and 90-100 % tumorous lesion was observed with embryonal carcinoma – 42.86 % and 28.57 % correspondingly (Table 3).

In group pT₂, as well as in group pT₁, some tumors with the highest testicular lesion rate (seminoma) were registered here much more seldom than the tumors with less grade of tumorous lesion (embryonal carcinoma). Therefore, nevertheless the estimated average of tumorous lesion in stage pT₂ was higher than this figure in stage pT₁, its high rate is not typical for the seminoma in stage pT₂.

Stage pT₃ is more invasive than the previous ones, as the tumor spreads to spermatic cord in this stage (Table 2). Thus, the majority of patients were diagnosed embryonal carcinoma – 38.24 %, the second highest percentage rate was registered with yolk sac tumor, postpubertal-type – 16.67 %. The least percentage rate was observed with mixed TGCT and seminoma – 6.82 and 10.67 % correspondingly. It should be noted that stage pT₃ in TGCT the 0-50 % of tumorous lesion was not registered in any of the cases observed, except for the embryonal carcinoma cases, which was identified in 7,69 % of patient. The less frequent 90-100 % tumorous lesion within this stage were registered with yolk sac tumor, postpubertal-type and embryonal carcinoma – 50.00 and 61.54 % correspondingly and the most frequent – with mixed TGCT, which amounted to 83.33 % (Table 3). The given data testify that major tumorous lesion grade is highly typical for this stage.

Therefore, the occurrence regularities, received due to the investigation in TGCT, namely, a massive reduction of number of patients with respect to advance in pT stage, is characteristic only of seminoma and teratoma, postpubertal-type. As to embryonal carcinoma, the number of patients with stage pT₂ and pT₃ was, on the contrary, 2 and 1,9 times bigger than the number of patients with stage pT₁. The percentage of patients with yolk sac tumor, postpubertal-type and mixed TGCT, in stages pT₁ and pT₂, was almost the same and was rather high (from 40 to 50 %); the decrease in the number of patients was observed only in

stage pT₃; at that, it was less characteristic of yolk sac tumor, postpubertal-type, than of mixed TGCT. The significant discrepancy between the total data rate and the data rate of a number of certain histological types of tumors occurs due to the following: out of all the cases of TGCT in stage pT₁, which can be considered as 100 %, seminoma produced 60.48 %, mixed TGCT made 25.75 %, whereas, other tumors' rate in this stage was no more than 5%.

Category pN

When analyzing the ordering of pN stage as to the incidence rate in investigated TGCT, it should be noted that stage pN₀ significantly prevails (64.78 %) over stage pN₁ (12.29 %), pN₂ (13.62 %) and pN₃ (9.30 %). Besides, although the amount of occurrences of stage pN₃ was less numerous than the one, registered in stages pN₁ and pN₂, as a whole, the amount of occurrences of stage pN₀ was 1,8 times more numerous than the one in stages pN₁, pN₂ and pN₃, taken together (diagram 4). Therefore, active lymphogenic metastasis in observed TGCT was not that severe and was registered in 35.22 % overall.

Diagram 4.



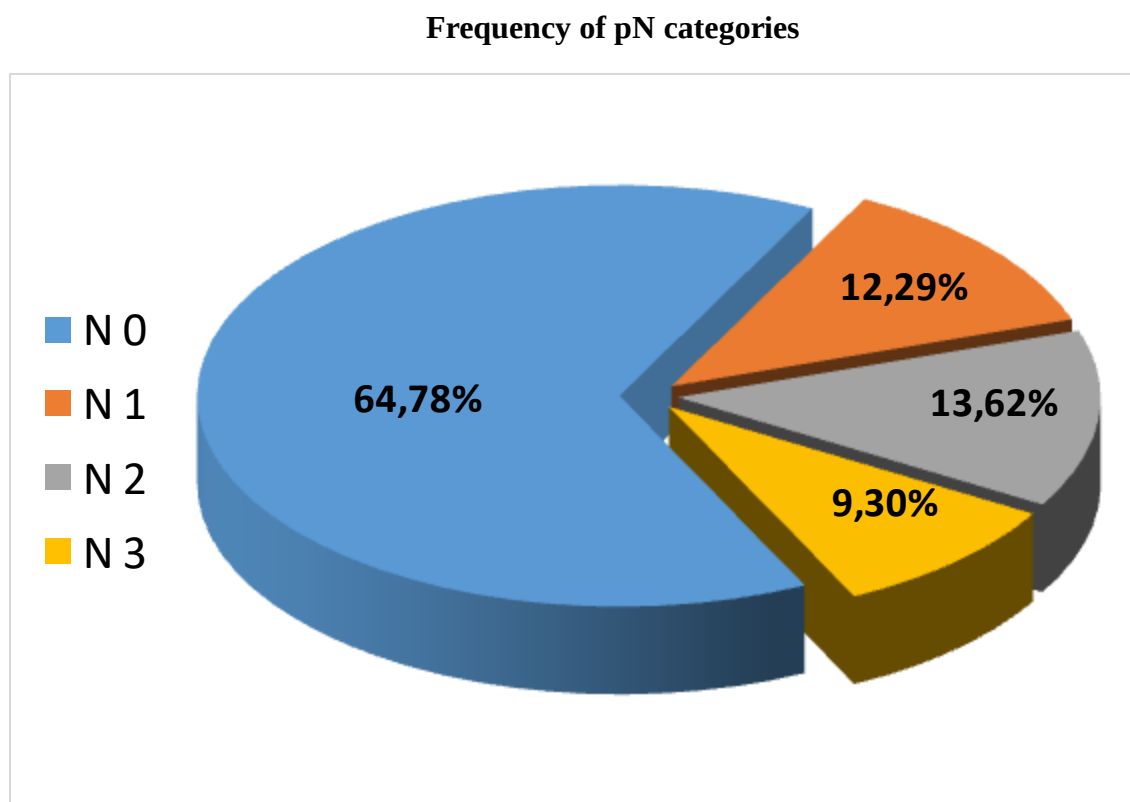

Analyses of the correlation of stages pT and pN demonstrated that lymphogenic metastases were not observed in patients with stage pT₁. Though, stages pT₂ and pT₃ presented quite a different result – number of patients with lymphogenic metastases amounted to 84.04 % and 65.79 % correspondingly. A special attention should be given to the fact that,

during the investigation, lymphogenic metastasis occurred more frequently at the early stage of pT₂, than it did at the same stage of pT₃; and the number of patients, who did not have lymphogenic metastasis in stage pT₃, was twice as big as the number of patients in stage pT₂. This can be explained by the fact that the percentage rate of patients in stage pT₂, who did not have vascular invasion, made 8.51%, and that of patients in stage pT₃ – 23.68 %, which lays emphasis on the highly important role of vascular invasion as to the development of lymphogenic metastasis. Concerning stage pT₄, metastatic affection of lymph nodes was registered in both observations (Table 4).

Table 4.

Distribution of pN categories depending on pT categories

	pT₁ (n=167)		pT₂ (n=94)		pT₃ (n=38)		pT₄ (n=2)	
	Absolute value	Percentage value	Absolute value	Percentage value	Absolute value	Percentage value	Absolute value	Percentage value
pN₀	167	100.0	15	15.96	13	34.21	0	0.00
pN₁	0	0.00	29	30.85	8	21.05	0	0.00
pN₂	0	0.00	32	34.04	7	18.42	2	100.0
pN₃	0	0.00	18	19.15	10	26.32	0	0.00

The average percentage of the testicular lesion in pN₀ stage was statistically ($p < 0,05$) less than that of stage pN₂, and had a strong tendency to its decrease in stages pN₁ and pN₃ ($t=1,84$ and $t=1,85$ correspondingly). At that, stages pN₁, pN₂ and pN₃, which are associated with lymphogenic metastasis, did not differ statistically (Table 5).

Table 5.

Average percentage of the tumorous lesion in various pN categories

pN₀	pN₁	pN₂	pN₃
71.47 ± 3.23 %	84.05 ± 6.02 %	84.36 ± 5.67 %	85.23 ± 6.71 %

After a more detailed investigation of the grade of TGCT, it was determined that the amount of patients in stage pN₀, with 0-50% of tumorous lesion, was the most numerous, and that of with 50-100 % of tumorous lesion – therefore, less numerous (with 90-100 % of tumorous lesion, likewise) among all the pN stages. Besides, the stated data of stages pN₁, pN₂ and pN₃ were just insignificantly different (diagram 5).

Stage pN₀ was more frequently registered in the investigated TGCT of patients with teratoma, postpubertal-type and seminoma – 88.89 % and 76.67 % of cases correspondingly; it was less frequent in patients with yolk sac tumor, postpubertal-type and embryonal carcinoma (41.67 % and 47.06 % of cases correspondingly). Intermediate data value of the

incidence rate of tumorous progression, which is characterized with the absence of lymphogenic metastasis, demonstrated the group of mixed TGCT and amounted to 54.55 % of cases (Table 6).

Diagram 5.

Frequency of pN categories depending on tumorous lesion level



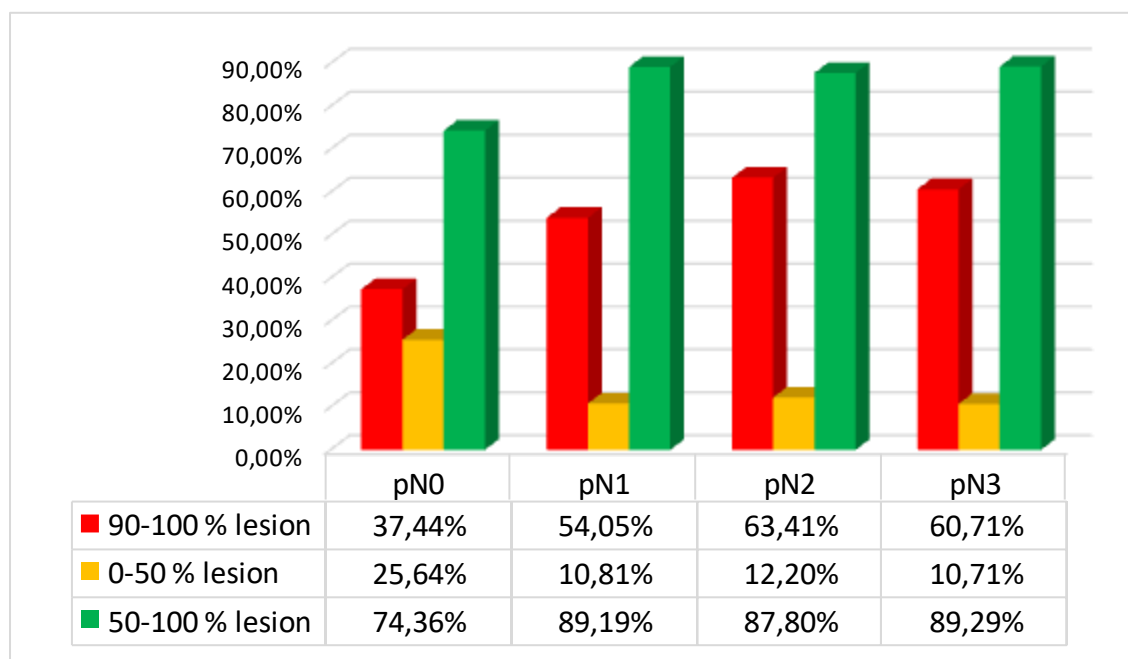

The analysis of testicular lesion grade in every group of the observed TGCT states that seminoma and yolk sac tumor, postpubertal-type were most frequently registered in stage pN₀ with 50-100 % and 90-100% of tumorous lesion (81.74 % and 46.09 %; 80.00 % and 60.00 % of patients correspondingly). At that, 0-50 % of tumorous lesion was more often detected with embryonal carcinoma and teratoma, postpubertal-type (43.75 % and 37.50 % of cases). Thus, the analysis of stage pN₀ showed the same regularity as that of pT₁ stage, that was presented earlier, namely, the tumor, characterized by a considerable testicular damage (seminoma), is highly rated as to relation to less advanced malignancy stage, and it is characterized by the absence of lymphogenic metastasis (pN₀); and, alternatively, certain tumors, which were less demonstrated in category pN₀ (embryonal carcinoma), are characterized by less damaged testis (Table 6).

Stage pN₁ was most frequently observed with embryonal carcinoma and yolk sac tumor, postpubertal-type – 17.65 % and 16.67 % of patients correspondingly; it was less frequent with seminoma, teratoma, postpubertal-type and mixed TGCT – 10.67 %, 11.11 % and 11.36 % of cases correspondingly. The most considerable testicular lesion (90-100 %) in stage pN₁

was registered with seminoma (68.75 % of cases), it was also an important sign with yolk sac tumor, postpubertal-type and mixed TGCT – 50.00 % of patients each; and embryonal carcinoma gave the least percent – 33.33 % of patients (Table 6).

Table 6.

Distribution of TGCT depending on pN categories and tumorous lesion level

TGCT	pN category	Tumorous lesion level									
		0-90 %		90-100 %		0-50 %		50-100 %		Всього	
		Absolute value	Percentage value	Absolute value	Percentage value	Absolute value	Percentage value	Absolute value	Percentage value	Absolute value	Percentage value
Seminoma	N ₀	62	53.91	53	46.09	21	18.26	94	81.74	115	76.67
	N ₁	5	31.25	11	68.75	2	12.50	14	87.50	16	10.67
	N ₂	3	33.33	6	66.67	0	0.00	9	100.0	9	6.00
	N ₃	4	40.00	6	60.00	1	10.00	9	90.00	10	6.67
Embryonal carcinoma	N ₀	11	68.75	5	31.25	7	43.75	9	56.25	16	47.06
	N ₁	4	66.67	2	33.33	2	33.33	4	66.67	6	17.65
	N ₂	4	57.14	3	42.86	2	28.57	5	71.43	7	20.59
	N ₃	1	20.00	4	80.00	1	20.00	4	80.00	5	14.71
Yolk sac tumor, postpubertal-type	N ₀	2	40.00	3	60.00	1	20.00	4	80.00	5	41.67
	N ₁	1	50.00	1	50.00	0	0.00	2	0.00	2	16.67
	N ₂	2	66.67	1	33.33	2	66.67	1	33.33	3	25.00
	N ₃	0	0.00	2	100.0	0	0.00	2	100.0	2	16.67
Teratoma, postpubertal-type	N ₀	6	75.00	2	25.00	3	37.50	5	62.50	8	88.89
	N ₁	1	100.0	0	0.00	0	0.00	1	100.0	1	11.11
	N ₂	0	0.00	0	0.00	0	0.00	0	0.00	0	0.00
	N ₃	0	0.00	0	0.00	0	0.00	0	0.00	0	0.00
Spermatocytic tumor	N ₀	0	0.00	0	0.00	0	0.00	0	0.00	0	0.00
	N ₁	1	50.00	1	50.00	0	0.00	2	100.0	2	66.67
	N ₂	0	0.00	0	0.00	0	0.00	0	0.00	0	0.00
	N ₃	1	100.0	0	0.00	0	0.00	1	100.0	1	33.33
Teratoma with somatic-type malignancy	N ₀	0	0.00	0	0.00	0	0.00	0	0.00	0	0.00
	N ₁	0	0.00	0	0.00	0	0.00	0	0.00	0	0.00
	N ₂	0	0.00	0	0.00	0	0.00	0	0.00	0	0.00
	N ₃	1	50.00	1	50.00	0	0.00	2	100.0	2	100.0
Teratoma, prepubertal-type	N ₀	2	100.0	0	0.00	2	100.0	0	0.00	2	100.0
	N ₁	0	0.00	0	0.00	0	0.00	0	0.00	0	0.00
	N ₂	0	0.00	0	0.00	0	0.00	0	0.00	0	0.00
	N ₃	0	0.00	0	0.00	0	0.00	0	0.00	0	0.00
Choriocarcinoma	N ₀	1	100.0	0	0.00	0	0.00	1	100.0	1	100.0
	N ₁	0	0.00	0	0.00	0	0.00	0	0.00	0	0.00
	N ₂	0	0.00	0	0.00	0	0.00	0	0.00	0	0.00
	N ₃	0	0.00	0	0.00	0	0.00	0	0.00	0	0.00
Mixed TGCT	N ₀	38	79.17	10	20.83	16	33.33	32	66.67	48	54.55
	N ₁	5	50.00	5	50.00	0	0.00	10	100.0	10	11.36
	N ₂	6	27.27	16	72.73	1	4.55	21	95.45	22	25.00
	N ₃	4	50.00	4	50.00	1	12.50	7	87.50	8	9.09

Thus, seminoma in this stage, which demonstrated the highest level of tumorous lesion, was detected most seldom. The same tendency was observed with mixed TGCT as well. As for embryonal carcinoma, which presented the highest rate in stage pN₁, it was characterized by relatively low level of tumorous lesion.

Stage pN₂ occurred most often with yolk sac tumor, postpubertal-type and mixed TGCT – 25.00 % of cases each; at that, in the group of embryonal carcinoma this stage was detected frequently enough – 20.59 % of cases, whereas stage pN₂ occurred only in 6 % of patients with seminoma; teratoma, postpubertal-type did not present this stage at all. Besides, 90-100 % of testicular tumorous lesion occurred in this stage most frequently with mixed testicular TGCT and seminoma – in 72.73 % and 66.67 % of patients correspondingly, and less frequently – with yolk sac tumor, postpubertal-type (33.33 % of patients). The same proportion of the observed TGCT was registered during the analysis of 50-100 % of the tumorous lesion (Table 6).

Therefore, patients with seminoma in stage pN₂, though having almost the highest testicular tumorous lesion rate, like in group pN₁, present the lowest percentage rate of the cases. Patients with yolk sac tumor, postpubertal-type were observed more frequently with the lowest stage of tumorous lesion in this group. With mixed TGCT, with respect to pN stages progressing, the advancement of testicular tumorous lesion stages was observed.

Embryonal carcinoma and yolk sac tumor, postpubertal-type presented the stage pN₃ most often – 14.71 % and 16.67 % of patients correspondingly; the least in number of cases in this stage were seminoma and mixed TGCT – 6.67 % and 9.09 % of patients correspondingly. At the same time, teratoma, postpubertal-type did not present stage pN₃, like in the previous group. At that, 90-100 % of tumorous lesion in stage pN₃ was most often presented by embryonal carcinoma and yolk sac tumor, postpubertal-type – 80.00 % and 100.0 % of patients correspondingly; and 50-100 % of tumorous lesion was frequently registered in all the observed TGCT and it ranged from 80.00 to 100.0 % of cases (Table 6).

So, in stage pN₃, embryonal carcinoma and yolk sac tumor, postpubertal-type are the TGCT, which were registered most frequently and had the highest grade of tumorous lesion.

Besides, during the analysis of the given classification category, it was detected that, though the overall percentage of patients in stage pN₀ was much higher than total percentage rate of stages pN₁, pN₂ and pN₃, this concerned only seminoma and teratoma, postpubertal-type. As well as, with embryonal carcinoma and yolk sac tumor, postpubertal-type things were different – the percentage of patients with lymphogenic metastasis prevailed the analogous index without lymphogenic metastasis.

Taking into consideration the stated above, it may safely be said that, on the whole, the level of tumorous lesion was higher in the observed TGCT, which had lymphogenic metastasis, than in the observed TGCT without lymphogenic metastasis. At that, yolk sac tumor, postpubertal-type, embryonal carcinoma and mixed TGCT, to a lesser extent though, are the most aggressive as to lymphogenic metastasis, even with the low level of tumorous lesion. As well as the tumors, which metastasize by lymphogenic way, though having a considerable level of tumorous lesion, include seminoma and teratoma, postpubertal-type.

Category S

The investigations of seromarkers – alpha-fetoprotein (AFP), β -human chorionic gonadotropin (β hCG), lactate dehydrogenase (LDH) are highly important for diagnosing and staging of TGCT [10, 17].

The stage of the investigated TGCT, in which the seromarkers' indices fall within normal limits (S_0), occurred most frequently and amounted to 53.82 % of cases. Second frequent stage was S_1 stage, which was registered in 37.54 % of patients. As to stage S_2 , it presented only 0.66 % of the observed patients (Diagram 6).

Diagram 6.



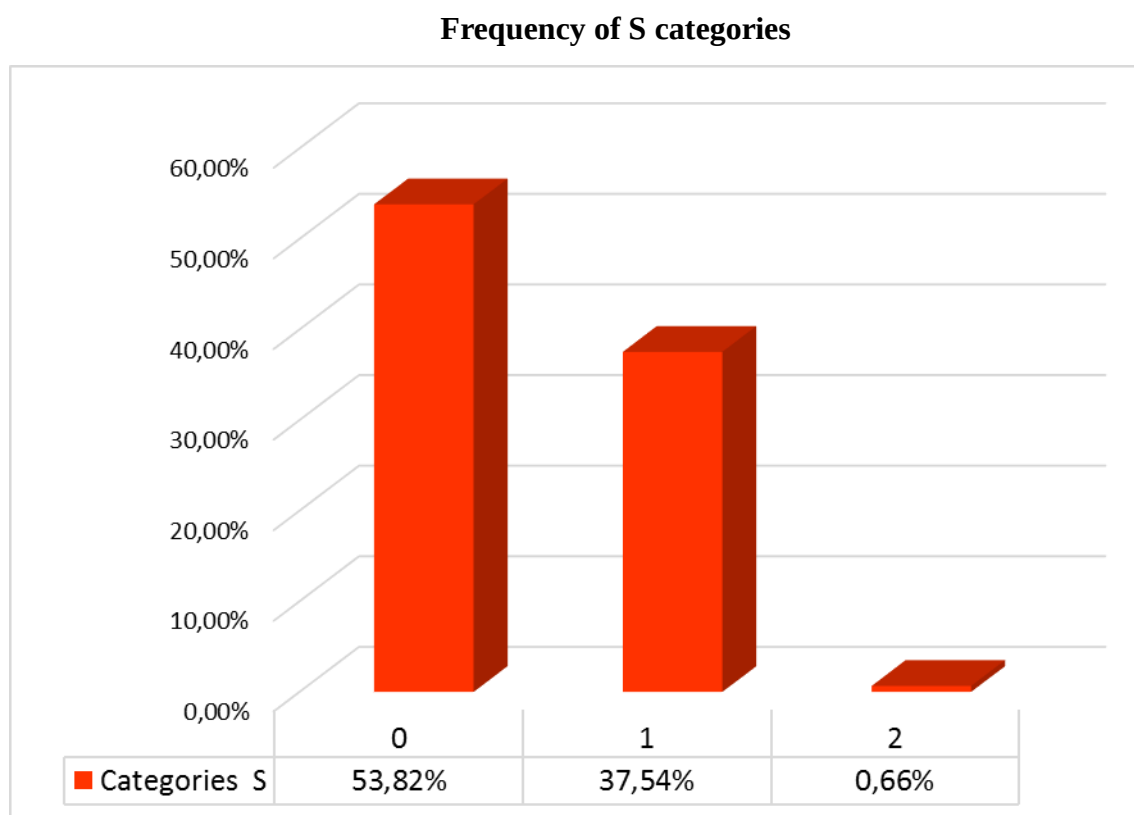

When analyzing the correlation of stages pT and pN with category S, it was revealed that with the advance from stage pT₁ to stage pT₃, (pT₄ presented only two cases), the

percentage of patients, with the seromarkers' indices falling within normal limits, progressively decreased, as well as the number of patients with stage S_1 increased; the same was registered with the progression from pN_0 to pN_4 . At that, only two S_2 stage cases were registered, which referred to the stages pT_1N_0 and pT_3N_3 (Table 7).

Table 7.

Distribution of S categories depending on pT and pN categories

	pT categories							
	pT ₁ (n=167)		pT ₂ (n=94)		pT ₃ (n=38)		pT ₄ (n=2)	
	Absolute value	Percentage value	Absolute value	Percentage value	Absolute value	Percentage value	Absolute value	Percentage value
S₀	110	65.87	38	40.43	13	34.21	1	50.00
S₁	40	23.95	51	54.26	21	55.26	1	50.00
S₂	1	0.60	0	0.00	1	2.63	0	0.00
	pN categories							
	pN ₀ (n=195)		pN ₁ (n=37)		pN ₂ (n=41)		pN ₃ (n=28)	
	Absolute value	Percentage value	Absolute value	Percentage value	Absolute value	Percentage value	Absolute value	Percentage value
S₀	120	61.54	20	54.05	15	36.59	7	25.00
S₁	56	28.72	16	43.23	25	60.98	16	57.14
S₂	1	0.51	0	0.00	0	0.00	1	3.57

The average percentage of the testicular tumorous lesion in S_0 and S_1 stages was not, statistically, much different from each other, and it amounted to 75.36 ± 3.39 % and 76.80 ± 3.97 % correspondingly. As it was stated before, concerning stage S_2 , it was presented with only two cases: 100 % of testicular lesion in stage pT_3N_3 and 35 % of testicular lesion in stage pT_1N_0 . In general, the indices of the TGCT tumorous lesion in S_0 and S_1 stages were not statistically much different from each other (Diagram 7).

Stage S_0 was most frequently observed on in patients with seminoma and teratoma, postpubertal-type – 81.33 % and 77.78 % of cases correspondingly; less frequently it occurred in patients with yolk sac tumor, postpubertal-type (8.33 % of cases). The intermediate data frequency indices of stage S_0 were stated with embryonal carcinoma and mixed TGCT – 26.47 % and 20.45 % of patients correspondingly. Besides, the analysis of the level of the testicular tumorous lesion in every group of the investigated TGCT showed, that in stage S_0

the 90-100 % of testicular lesion was most often registered with seminoma – 52.46 % of patients, and it occurred less frequently with mixed TGCT – 22.22 % of patients (Table 8).

Stage S₁ occurred most frequently with yolk sac tumor, postpubertal-type (83.33 % of patients), though embryonal carcinoma and mixed TGCT occurred rather frequently at the same stage, too (64.71 % and 70.45 % of cases correspondingly). In stage S₁ 90-100 % of testicular lesion occurred most frequently with yolk sac tumor, postpubertal-type (70.00 % of patients); the least percentage rate – with seminoma (20.00 % of cases) (Table 8).

Diagram 7.

Frequency of S categories depending on tumorous lesion level



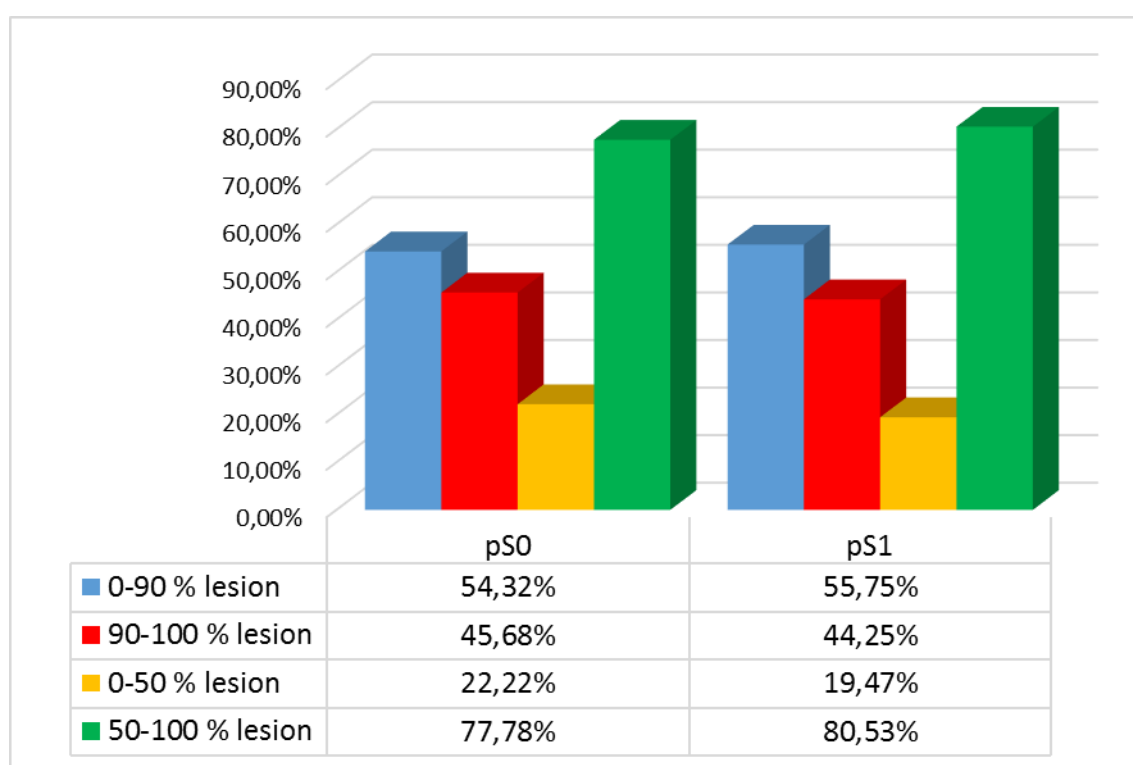

It should be emphasized that the decrease in the amount of patients in stage S₁, in relation to stage S₀, occurs only with seminoma and teratoma, postpubertal-type. As well as the amount of patients with embryonal carcinoma, yolk sac tumor, postpubertal-type and mixed TGCT in stage S₁, is, on the contrary, higher than the one in stage S₀ (Table 8).

Thus, we may come to the conclusion that, in general, irrespective the difference in the level of TGCT tumorous lesion in stages S₀ and S₁, the increased level of LDH, β hCG and AFP indicates a more unfavorable course of the disease, and it is approved by the increase in the amount of the patients with high level of the hormones mentioned above, when progressing in stages pT and pN. This fact is largely congruent with some of the publications [18-21]. At the same time, some literature presents the investigations, which prove that high

level of some seromarkers may be pseudopositive. For instance, it may respond to the production of β hCG by the pituitary gland in case of hypogonadism, which may develop with TGCT [22].

Besides, due to the mentioned above, it may be concluded that considerable tumorous lesion does not indicate the hormonal activity of the tumor and its relation to stages S_1 or S_2 . But, on the contrary, the correlation between the high level of some seromarkers and embryonal carcinoma, yolk sac tumor, postpubertal-type and mixed TGCT is evident – the higher is the percentage of testicular tumorous lesion, the higher is the level of suspicion that the tumor may be hormonally active.

Table 8.

Distribution of TGCT depending on S categories and tumorous lesion level

TGCT	S category	Tumorous lesion level									
		0-90 %		90-100 %		0-50 %		50-100 %		Всього	
		Absolute value	Percentage value	Absolute value	Percentage value	Absolute value	Percentage value	Absolute value	Percentage value	Absolute value	Percentage value
Seminoma	S_0	58	47.54	64	52.46	20	16.39	102	83.61	122	81.33
	S_1	12	80.00	3	20.00	3	20.00	12	80.00	15	10.00
	S_2	0	0.00	0	0.00	0	0.00	0	0.00	0	0.00
Embryonal carcinoma	S_0	6	66.67	3	33.33	5	55.56	4	44.44	9	26.47
	S_1	13	59.09	9	40.91	7	31.82	15	68.18	22	64.71
	S_2	0	0.00	1	100.0	0	0.00	1	100.0	1	2.94
Yolk sac tumor, postpubertal-type	S_0	1	100.0	0	0.00	1	100.0	0	0.00	1	8.33
	S_1	3	30.00	7	70.00	1	10.00	9	90.00	10	83.33
	S_2	0	0.00	0	0.00	0	0.00	0	0.00	0	0.00
Teratoma, postpubertal-type	S_0	5	71.43	2	28.57	3	42.86	4	57.14	7	77.78
	S_1	1	100.0	0	0.00	0	0.00	1	100.0	1	11.11
	S_2	0	0.00	0	0.00	0	0.00	0	0.00	0	0.00
Spermatocytic tumor	S_0	2	66.67	1	33.33	0	0.00	3	100.0	3	100.0
	S_1	0	0.00	0	0.00	0	0.00	0	0.00	0	0.00
	S_2	0	0.00	0	0.00	0	0.00	0	0.00	0	0.00
Teratoma with somatic-type malignancy	S_0	0	0.00	0	0.00	0	0.00	0	0.00	0	0.00
	S_1	1	50.00	1	50.00	0	0.00	2	100.0	2	100.0
	S_2	0	0.00	0	0.00	0	0.00	0	0.00	0	0.00
Teratoma, prepubertal-type	S_0	2	100.0	0	0.00	2	100.0	0	0.00	2	100.0
	S_1	0	0.00	0	0.00	0	0.00	0	0.00	0	0.00
	S_2	0	0.00	0	0.00	0	0.00	0	0.00	0	0.00
Choriocarcinoma	S_0	0	0.00	0	0.00	0	0.00	0	0.00	0	0.00
	S_1	1	100.0	0	0.00	0	0.00	1	100.0	1	100.0
	S_2	0	0.00	0	0.00	0	0.00	0	0.00	0	0.00
Mixed TGCT	S_0	14	77.78	4	22.22	5	27.78	13	72.22	18	20.45
	S_1	32	51.61	30	48.39	11	17.74	51	82.26	62	70.45
	S_2	1	100.0	0	0.00	1	100.0	0	0.00	1	1.14

Category «Distant metastasis»

Distant metastasis were detected only in 10.30 % of all the observed TGCT cases. Among them, in 87.10 % of cases metastasis were located in lungs, 16.13 % and 6.45 % of cases – in liver and bones correspondingly. At that, 9.98 % of cases presented multiple localization, in 6.45 % of cases the lungs and liver were both damaged, in 3.23 % of cases – bones and the lungs.

The average percentage of the testicular tumorous lesion in cases with distant metastasis amounted to 83.55 ± 6.66 % and it was not statistically different from the one in cases without distant metastasis (75.19 ± 2.63 %), though, it had a tendency to increase in the moderate range ($t=1.17$).

It should also be emphasized that when TGCT damaged the 90-100 % of the testis, the frequency rate of the distant metastasis was 1.8 times higher than that of the 0-90 % of testicular lesion. If to compare the frequency rate of the distant metastasis development between 0-50 % and 50-100 % of testicular lesion cases, the result is even more evidently shows that distant metastasis developed 4.2 times more often in patients with a considerable tumorous lesion (Diagram 8).

Diagram 8.

Frequency of distant metastasis depending on tumorous lesion level



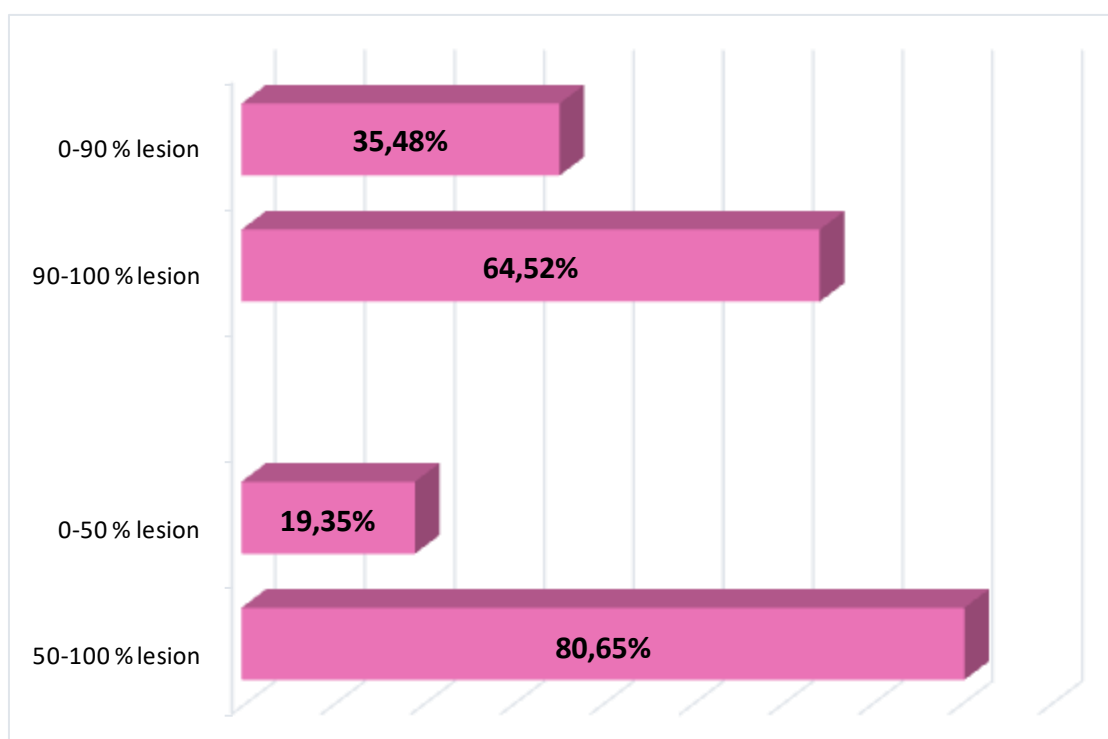

When analyzing the correlation of categories pT, pN and S with distant metastasis it was revealed that with the advance from stage pT₁ to stage pT₃ (pT₄ presented only two

cases), their percentage rate increased; at that, the distant metastasis were not registered in pT₁ stage patients. Patients in stages pN₂ and pN₃ with distant metastasis cases presented the percentage, much higher than the one in stages pN₀ and pN₁, which demonstrated a very low percentage rate. Besides, the indices of pN₀ stage were a bit higher than the ones in pN₁ stage, which can be explained by a higher percentage rate of more aggressive embryonal carcinoma and yolk sac tumor, postpubertal-type in stage pN₀. As to category S, only 1.23 % of patients presented distant metastasis in stage S₀, whereas every fifth patient in stage S₁ presented distant metastasis. Patients with TGCT in stage S₂ presented only two cases, one of them – with distant metastasis (Table 9).

Table 9.

Distribution of patients with distant metastasis depending on pT, pN and S categories

		pT categories							
		pT ₁ (n=167)		pT ₂ (n=94)		pT ₃ (n=38)		pT ₄ (n=2)	
		Absolute value	Percentage value	Absolute value	Percentage value	Absolute value	Percentage value	Absolute value	Percentage value
Distant metastasis	+	0	0.00	16	17.02	14	36.84	1	50,00
	–	167	100.0	78	82.98	24	63.16	1	50,00
		pN categories							
		pN ₀ (n=195)		pN ₁ (n=37)		pN ₂ (n=41)		pN ₃ (n=28)	
		Absolute value	Percentage value	Absolute value	Percentage value	Absolute value	Percentage value	Absolute value	Percentage value
Distant metastasis	+	7	3.59	1	2.70	12	29.27	11	39,29
	–	188	96.41	36	97.30	29	70.73	17	60,71
		S categories							
		S ₀ (n=162)		S ₁ (n=113)		S ₂ (n=2)			
		Absolute value	Percentage value	Absolute value	Percentage value	Absolute value	Percentage value		
Distant metastasis	+	2	1.23	24	21.24	1		50.00	
	–	158	97.53	88	77.88	1		50.00	

In general, as it was mentioned above, distant metastasis affected every tenth TGCT patient, though embryonal carcinoma presented distant metastasis more often, if to be compared with other tumors (38.24 % of cases). Second frequent, as to the distant metastasis frequency rate, were mixed TGCT (14.77 % of patients). This is proved by the fact that, in the majority of cases (76.92 %), one of the component of TGCT was presented by embryonal carcinoma. At that, none of the patients with yolk sac tumor, postpubertal-type and teratoma, postpubertal-type presented distant metastasis, and seminoma presented only 2.67 % of cases. It should also be noted that the 90-100 % of tumorous lesion was registered much more often in patients with distant metastasis than in cases without the latter (Table 10).

Table 10.

Distribution of TGCT with distant metastasis depending on tumorous lesion level

TGCT	Distant metastasis	Tumorous lesion level									
		0-90 %		90-100 %		0-50 %		50-100 %		Всего	
		Absolute value	Percentage value	Absolute value	Percentage value	Absolute value	Percentage value	Absolute value	Percentage value	Absolute value	Percentage value
All TGCT	+	11	35.48	20	64.52	6	19.35	25	80.65	31	10.30
	–	154	57.04	116	42.96	56	20.74	214	79.26	270	89.71
Seminoma	+	1	25.00	3	75.00	0	0.00	4	100.0	4	2.67
	–	73	50.00	73	50.00	24	16.44	122	83.56	146	97.33
Embryonal carcinoma	+	6	46.15	7	53.85	3	23.08	10	76.92	13	38.24
	–	14	66.67	7	33.33	9	42.86	12	57.14	21	61.76
Yolk sac tumor, postpubertal-type	+	0	0.00	0	0.00	0	0.00	0	0.00	0	0.00
	–	5	41.67	7	58.33	3	25.00	9	75.00	12	100.0
Teratoma, postpubertal-type	+	0	0.00	0	0.00	0	0.00	0	0.00	0	0.00
	–	7	77.78	2	22.22	3	33.33	6	66.67	9	100.0
Spermatocytic tumor	+	0	0.00	0	0.00	0	0.00	0	0.00	0	0.00
	–	2	66.67	1	33.33	0	0.00	3	100.0	3	100.0
Teratoma with somatic-type malignancy	+	0	0.00	1	100.0	0	0.00	1	100.0	1	50.00
	–	1	100.0	0	0.00	0	0.00	1	100.0	1	50.00
Teratoma, prepubertal-type	+	0	0.00	0	0.00	0	0.00	0	0.00	0	0.00
	–	2	100.0	0	0.00	2	100.0	0	0.00	2	100.0
Choriocarcinoma	+	0	0.00	0	0.00	0	0.00	0	0.00	0	0.00
	–	1	100.0	0	0.00	0	0.00	1	100.0	1	100.0
Mixed TGCT	+	4	30.77	9	69.23	3	23.08	10	76.92	13	14.77
	–	49	65.33	26	34.67	15	20.00	60	80.00	75	85.23

Therefore, the development of distant metastasis in TGCT occurs due to a considerable tumorous lesion level (especially in 90-100 % of tumorous lesion), which is a significant risk

factor of distant metastasis development, as well as the lymphogenic metastasis in advanced pN stages, and increased level of diagnostically significant hormones, though to a lesser degree.

We may also state that, taking into consideration distant metastasis, and on the whole, embryonal carcinoma is the most aggressive TGCT, when it is either single-component or is presented as an element of a multicomponent tumor, which is coherent with literature data [23].

Summary

1. On the time of presentation and examination of patients with seminoma and teratoma, postpubertal-type the number of patients in low tumor stage pT₁ typically prevail the one in stages pT₂–pT₄. And the number of patients with embryonal carcinoma, yolk sac tumor, postpubertal-type and mixed TGCT in more advanced stages of category pT prevailed the one in stage pT₁.

2. In TGCT, the pT stages increase was generally present with the increase of testicular tumorous lesion level, except for seminoma and embryonal carcinoma: seminoma was characterized by a high testicular tumorous lesion level, when presenting high index rate in initial pT₁ stage identification; as well as embryonal carcinoma, on the contrary, was less presented in category pT₁, though, at the same time, it was characterized by a low tumorous lesion of the testis.

3. Lymphogenic metastasis in TGCT, generally, did not occur frequently; at that, the testicular tumorous lesion level in patients with lymphogenic metastasis was higher than in the patients without lymphogenic metastasis. yolk sac tumor, postpubertal-type, embryonal carcinoma and mixed TGCT, though to a lesser extent, are the neoplasms, which metastasize by lymphogenic way even in case of low tumorous lesion level. As for seminoma and teratoma, postpubertal-type, they, on the contrary, metastasize by lymphogenic way less frequently, despite high testicular tumorous lesion level.

4. Increase in LDH, β hCG and AFP indicates a more unfavorable course of TGCT. Besides, considerable tumorous lesion in patients with seminoma it is not associated with hormonal activity of the tumor, and it is vice versa with embryonal carcinoma, yolk sac tumor, postpubertal-type and mixed TGCT.

5. Considerable tumorous lesion is connected with the development of distant metastasis in TGCT and is a significant risk factor of their development together with lymphogenic metastasis at the advanced stages of pN and increase in LDH, β hCG and AFP. The patients with embryonal carcinoma are most frequently affected by distant metastasis.

6. As to the pTNS categories, the most aggressive TGCT are: embryonal carcinoma and, in a lesser extent, yolk sac tumor, postpubertal-type. Less aggressive are: seminoma and teratoma, postpubertal-type; as for mixed TGCT, they are in intermediate position.

References:

1. Trabert B. International patterns and trends in testicular cancer incidence, overall and by histologic subtype, 1973-2007 / B. Trabert, J. Chen, S.S. Devesa, F. Bray, K.A. McGlynn // *Andrology*. – 2015. – V. – 3. – P. 4–12.
2. Albers P., Albrecht W., Algaba F. et al. // *EAU Guidelines on Testicular Cancer*. – 2011. – P. 304–319.
3. Dieckmann K.P., Pichlmeier U. Clinical epidemiology of testicular germ cell tumors // *World J. Urol.* – 2004. – V. 22. – P. 2–14.
4. Garner M.J., Turner M.C., Ghadirian P., Krewski D. Epidemiology of testicular cancer: an overview // *Int. J. Cancer*. – 2005. – V.116. – P. 331–339.
5. Reuter V.E. Origins and molecular biology of testicular germ cell tumors // *Mod. Pathol.* – 2005. – V. 18, №2. – P. 51–60.
6. Oosterhuis J.W. Testicular germ-cell tumours in a broader perspective / J.W. Oosterhuis, L.H. Looijenga // *Nat. Rev. Cancer*. – 2005. – V. 5. – p. 210–222.
7. Stang A. Gonadal and extragonadal germ cell tumours in the United States, 1973-2007 / A. Stang, B. Trabert, N. Wentzensen, M.B. Cook, C. Rusner, J.W. Oosterhuis // *Int. J. Androl.* – 2012. – V. 35. – p. 616–625.
8. Baird D.C. Testicular Cancer: Diagnosis and Treatment / D.C. Baird, G.J. Meyers, J.S. Hu // *Am. Fam. Physician*. – 2018. – V. 97, № 4. – P. 261–268.
9. Ghazarian A.A. Future of testicular germ cell tumor incidence in the United States: Forecast through 2026 / A.A. Ghazarian, S.P. Kelly, S.F. Altekruse, P.S. Rosenberg, K.A. McGlynn // *Cancer*. – 2017. – V. 123, №12 – P. 2320–2328.
10. Сивак Л.А., Лялькін С.А., Стаховський О.Е., Войленко О.А., Касап Н.В., Кліманов М.Ю., Майданевич Н.М., Аскольський А.В. Лікування хворих на герміногенні пухлини яєчка: сучасні стратегії та оцінка результатів терапії // *Клінічна онкологія*. – 2012. – №1. – С. 104–108.
11. Huyghe E. Increasing incidence of testicular cancer worldwide: a review / E. Huyghe, T. Matsuda, P. Thonneau // *J. Urol.* 2003. – V. 170, №1. – P. 5–11.
12. Bray F., Richiardi L., Ekbom A., Pukkala E., Cuninkova M., Möller H. Trends

in testicular cancer incidence and mortality in 22 European countries: continuing increases in incidence and declines in mortality / F. Bray, L. Richiardi, A. Ekbom, E. Pukkala, M. Cuninkova, H. Møller // *Int. J. Cancer*. – 2006. – V. 118. – p. 3099–3111.

13. Бюлетень Національного канцер-реєстру «Рак в Україні, 2016–2017», Київ. – 2017, №19.

14. WHO Classification of Tumours of the Urinary System and Male Genital Organs, In: Eble Holger Moch, Peter A. Humphrey, Thomas M. Ulbright, Victor E. Reuter. Lyons: IARC Press, 2016: 218, pp. 184–258.

15. Testicular germ cell tumors: revisiting a series in light of the new WHO classification and AJCC staging systems, focusing on challenges for pathologists [Electronic resource] / J. Lobo, A. L. Costa, B. Vilela-Salgueiro [et al.] // *Hum. Pathol.* – 2018. – Mode of access: <https://doi.org/10.1016/j.humpath.2018.07.016> (date of appeal: 03.09.2018). – Title from the screen.

16. Matabuena-Tamez P. Bilateral and synchronous testicular teratoma: a case report and literature review / P. Matabuena-Tamez, P. Canepa-Fernández, L.C. Valencia-García, C. Gutiérrez-Samperio, M.A. Gallegos-Corona // *Cir. Cir.* – 2015. – V. 83, № 6. – P. 527–531.

17. Albers P., Albrecht W., Algaba F. et al. Guidelines on Testicular Cancer // *Europ. Urol.* – 2005. – V. 48. – P. 885–894.

18. Nastały P. Circulating tumor cells in patients with testicular germ cell tumors / P. Nastały, C. Ruf, P. Becker, N. Bednarz-Knoll, M. Stoupiec, R. Kavsur, H. Isbarn, C. Matthies, W. Wagner, D. Höppner, M. Fisch, C. Bokemeyer, S. Ahyai, F. Honecker, S. Riethdorf, K. Pantel // *Clin. Cancer. Res.* – 2014. – V. 20, № 14. – P. 3830–3841.

19. Shimada S. Late relapse of testicular cancer at the pelvis with elevated AFP levels : A case report / S. Shimada, H. Kinoshita, T. Yoshida, K. Takayasu, T. Mishima, K. Yoshida, M. Yanishi, H. Inui, M. Sugi, T. Matsuda // *Hinyokika Kiyo. Acta Urol. Jap.* – 2018. V. 64, № 3. – p. 131–134.

20. Shen J. Epidemiologic study of 230 cases of testicular/paratesticular tumors or masses: 15-year experience of a single center / J. Shen, Y. Bi, X. Wang, L. Lu, L. Tang, Y. Liu, H. Chen, B. Zhang // *J. Pediatr. Surg.* – 2017. – V. 52, № 12. – P. 2056–2060.

21. Leman E.S. Prognostic features and markers for testicular cancer management / E.S. Leman, M.L. Gonzalgo // *Indian J. Urol.* – 2010. – V. 26, № 1. – P. 76–81.

22. Takizawa A. The usefulness of testosterone administration in identifying false-positive elevation of serum human chorionic gonadotropin in patients with germ cell tumor /

A. Takizawa, K. Kawai, T. Kawahara, T. Kojima, S. Maruyama, N. Shinohara, S. Akamatsu, T. Kamba, T. Nakamura, O. Ukimura, R. Jikuya, T. Kishida, K. Kakimoto, K. Nishimura, T. Harabayashi, S. Nagamori, S. Yamashita, Y. Arai, Y. Sawada, N. Sekido, H. Kinoshita, T. Matsuda, T. Nakagawa, Y. Homma, H. Nishiyama // J. Cancer Res. Clin. Oncol. – 2018. – V. 144, № 1. – P. 109–115.

23. Potapov S. Peculiarities of catenin activity in the embryonal testicular carcinoma / S. Potapov, R. Sidorenko, D. Galata, N. Stratiy, V. Gargin // Georgian medical news. – 2016. - №12 (261). – P. 68-73.