

Brożyna Klaudia, Tkaczyk Jędrzej, Baltaziak Katarzyna, Ciechański Krystian, Baltaziak Lucyna, Rejdak Robert. Treatment of age related macular degeneration (AMD) currently and in the past. *Journal of Education, Health and Sport*. 2018;8(8):850-861. eISSN 2391-8306. DOI <http://dx.doi.org/10.5281/zenodo.1403011>
<http://ojs.ukw.edu.pl/index.php/johs/article/view/5860>

The journal has had 7 points in Ministry of Science and Higher Education parametric evaluation. Part b item 1223 (26/01/2017).
1223 Journal of Education, Health and Sport eissn 2391-8306 7

© The Authors 2018:

This article is published with open access at Licensee Open Journal Systems of Kazimierz Wielki University in Bydgoszcz, Poland
Open Access. This article is distributed under the terms of the Creative Commons Attribution Noncommercial License which permits any noncommercial use, distribution, and reproduction in any medium, provided the original author (s) and source are credited. This is an open access article licensed under the terms of the Creative Commons Attribution Non commercial license Share alike. (<http://creativecommons.org/licenses/by-nc-sa/4.0/>) which permits unrestricted, non commercial use, distribution and reproduction in any medium, provided the work is properly cited.

The authors declare that there is no conflict of interests regarding the publication of this paper.

Received: 02.06.2018. Revised: 18.06.2018. Accepted: 24.08.2018.

Treatment of age related macular degeneration (AMD) currently and in the past

**Klaudia Brożyna¹, Jędrzej Tkaczyk¹, Katarzyna Baltaziak²,
Krystian Ciechański¹, Lucyna Baltaziak³, Robert Rejdak³**

¹Student`s Research Group at the Department of Epidemiology and Clinical Research Methodology, Medical University of Lublin

²Student`s Research Group at the Clinical Department of Ophthalmology, Medical University of Lublin

³Clinical Department of General Ophthalmology, Medical University of Lublin

Abstract:

Age-related macular degeneration (AMD) is a disease that blurs the sharp, central vision you need for “straight-ahead” activities such as reading, sewing, and driving. AMD affects the macula, the part of the eye that allows you to see fine detail. AMD causes no pain.

AMD is an irreparable disorder, which mostly occurs among people after 50. Nowadays the pathogenesis of AMD is still not entirely clarified, however, this disorder has multifactor background, which include interactions between genetic and environmental factors. AMD is divided into two forms: exudative (“wet”) and nonexudative (“dry”). The treatment of age-related macular degeneration depends on the stage of the disease progression. One of the first methods of treatment of exudative AMD was laser photocoagulation with argon laser. Currently, this kind of treatment is used in certain cases of neovascularization in extrafoveal

area. Next elderly method of therapy of AMD was a photodynamic therapy (PDT) at year 2000. The treatment consist in intravenous injection of verteporfin and a laser at the same time. At 2002 was in use transpupillary thermotherapy (TTT).

Last few years for treatment AMD is used antagonist of vascular endothelial growth factor (VEGF). We distinguish: pegatanib, ranibizumab, bevacizumab and aflibercept. Nowadays all of available methods do not eliminate causes of that disorder and in this connection currently treatment is still symptomatic. Apart from every mentioned method above, nutritional therapy is also essential and it decrease the risk of progression of AMD. The diet should contain products full of vitamin C,E, beta carotene, zinc and cooper.

Introduction:

Age-related macular degeneration (AMD) is an irreparable disorder, which mostly occurs after age 50 (above 60 years old). The disease can unavoidably leads to serious visions loss, even to absolute blindness [1,2,3]. Nowadays the pathogenesis of AMD is still not entirely clarified, however this disorder has multifactor background, which include interactions between genetic and environmental factors [4]. According to past nomenclature AMD is divided into three groups, which contain early nonexudative ("dry"), late nonexudative ("athropic") and exudative/neovascular ("wet") [5]. Dry form is the most frequent and it occurs among more than 90% cases with AMD [6]. Patients with non-exudative type have small to no central vision loss [5].This group contains pigmentary modifications, drusen, basal laminar and linear deposits [7]. In the case of wet form of AMD, which is known as a less frequent one (10% of patients with AMD), it is known that the legal blindness is caused by choroidal neovascularization, tinal angiomatous proliferation or retinal pigment epithelial detachment [8, 9, 10]. Nowadays, there are little changes in nomenclature, which distinguish early AMD, in which the neovascularization is absent and late AMD, in which neovascularization is present[11]. That division has a purpose to show that there is a consistency between each forms of AMD and the early stadium can become more advanced like geographic atrophy and exudative form [12].



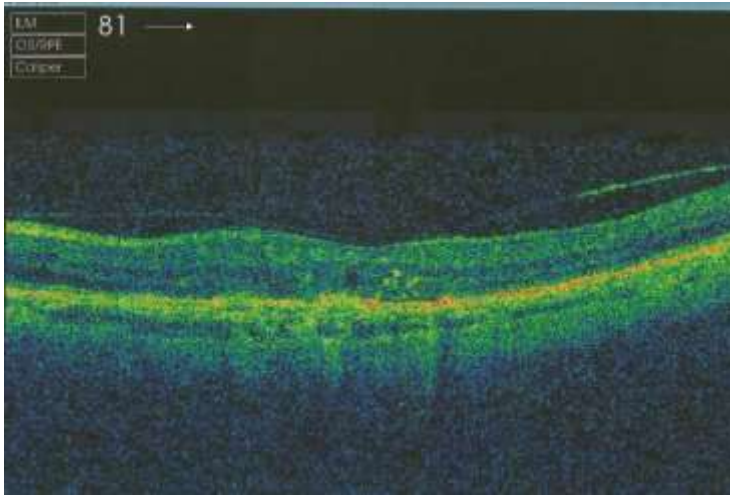

AMD, RPE disorder



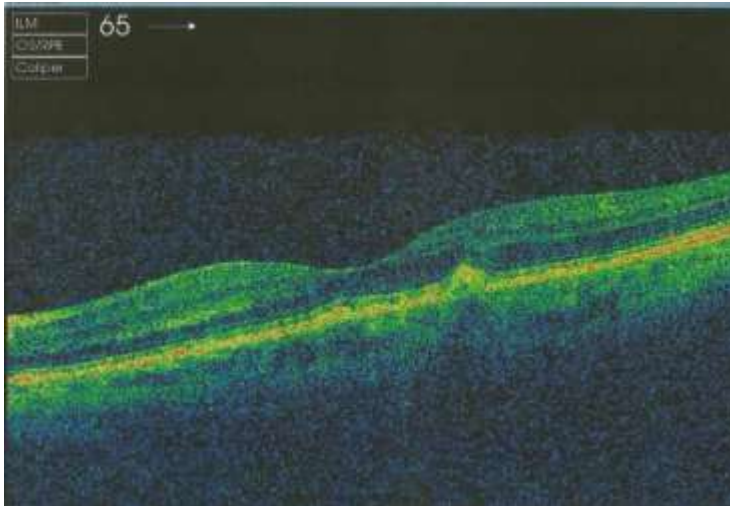

OCT- AMD dry form, drusen



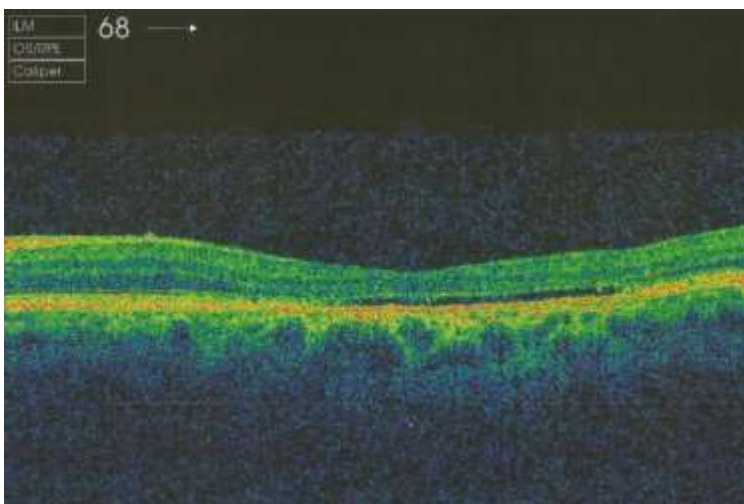

OCT- AMD wet form, visible fluid



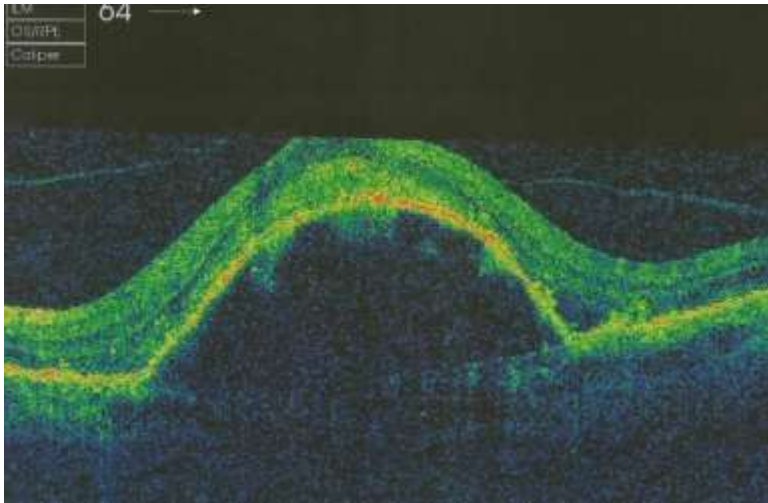

OCT- AMD wet form with pigment epithelium detachment (PED)



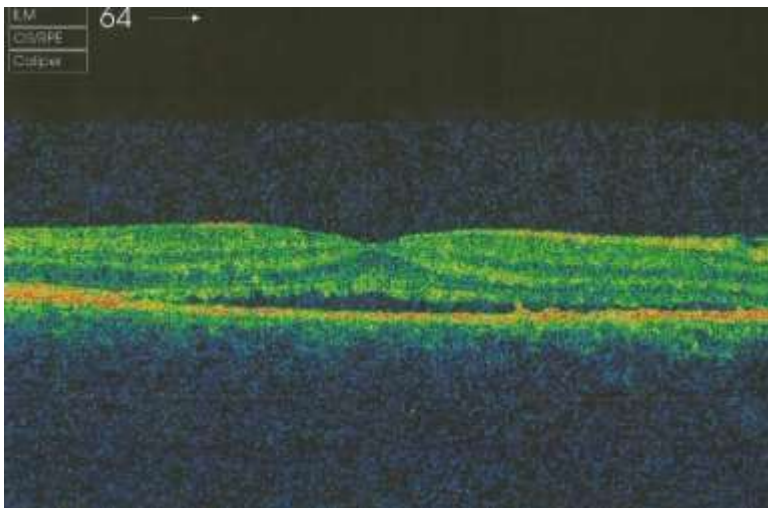

OCT- AMD wet form with retinal detachment

Aim of study:

The aim of study is to analyze ways of treatment of age-related macular degeneration through years.

Material and Methods:

The data comes from database PubMed, Google Scholar and own photos.

Results:

The treatment of age-related macular degeneration depends on the stage of the disease progression [13]. In the case of early stadium, the prevention is a cure and it contains nutritional therapy, full of antioxidants which are essential to improve function of cells of

macula [14]. One of the first methods of treatment of exudative AMD was laser photocoagulation with argon or another laser, which functioned within visible spectrum[15]. Effectiveness of this kind of treatment was visible in extrafoveal lesions[16,17]. Nonetheless, the outcome in parafoveal lesions was less spectacular[18,19]. Unfortunately, this method is connected with a high recurrence rate of disease, mainly severe visual loss [20]. According to data relapse of disorder with visual forfeiture took place between early post-treatment period and 5 years later. Nowadays green argon laser (514nm) has been substituted by Green 532-nm frequency-doubled Nd-YAG [21]. Currently, this kind of treatment is used in certain cases of neovascularization in extrafoveal area. Next elderly method of therapy of AMD is a photodynamic therapy (PDT). The treatment consist in intravenous injection of verteporfin, which is activated in neovascularization areas by a laser with small energy and wavelength 689 nm. This process leads to destruction and occlusion of pathological vessels by reactive oxygen species [15]. It is known, that in some cases PDT has to be repeated to achieve therapeutic success, although long-term response is variable with a different time of recurrence of disease in spite of several retreatments [21]. According to data 29% of patient who gained PDT therapy for occult sub foveal choroidal neovascularization (CNV) lost 6 or more lines of vision and 55% of patients lost 3 or more lines of vision after 2 years [22]. Nowadays guidelines and data define that photodynamic therapy is dedicated to AMD with predominantly classic CNV [23,24,25]. Surveys shows mixed therapy with a PTD and intravitreal anti-VEGF can improve vision in cases in which monotherapy with anti-VEGF was insufficient [26]. It is known that both elderly forms of treatment like photocoagulation and photodynamic therapy can be also used among patients, who cannot have intravitreal injections [21].

The use of antiangiogenic factors and antagonist of vascular endothelial growth factor (VEGF) as a specific treatment of diseases was mentioned in the literature more than 40 years ago [27]. Pegaptanib is a antiangiogenic 28-base ribonucleic acid aptamer, which has an ability to bind and block VEGF, especially 165-amino-acid isoforms [28]. There were clinical trials performed, in which the research group was divided into 3 group, with different dose of pegaptanib (0.3, 1.0, 3.0 mg) and control group was given usual treatment with photodynamic therapy. The risk of serious loss of visual acuity was 10% in research group and 22% in control cohort. This therapy gives statistically significant results among patients with neovascular age-related degeneration [25]. It is known that increasing the dose of pegaptanib for more than 0.3 mg has no impact for improvement of visual acuity and stadium of disease [15]. Many surveys, performed on animal choroidal and retinal models, showed that rise up

of new vessels is inseparably bonded with VEGF [29,30]. Because of that fact anti-VEGF factors have started to be used in AMD therapy by intravitreal injections. Ranibizumab is one of the anti-VEGF monoclonal antibodies, which binds and inactivates all forms of VEGF [31]. Moreover, with its short intravitreal half time, good penetration to retina and fast systemic disposal, it is very safe and effective [32,33]. MARINA was one of the trial study, which was performed to compare effectiveness of ranibizumab (0.3 or 0.5 mg dose group) with sham group in 24-monthly therapy [33]. First results of a treatment by ranibizumab were seen quickly after 3 months, and the vision was stable till the end of the experiment. After this time, 90% of patient from “0,5mg group” kept stable vision without loss of more than 15 letters, while in control group was 53%[33]. Bevacizumab is recombinant, humanized monoclonal antibody, which binds with all VEGF isoforms [15]. It is also registered as a anti-angiogenic therapy among patients with oncological diseases such as colorectal cancer [34]. Results of one meta-analysis, which compared ranibizumab with bevacizumab detected no significant difference in change in best correct visual acuity (BCVA) after one year of treatment of neovascular AMD [35]. There are also surveys, in which the combination of bevacizumab and triamcinolon was examined. This mix was detected as a more effective treatment improving BCVA than monotherapy with bevacizumab [36]. Another commonly used treatment is aflibercept, which is a recombinant protein containing extracellular parts of VEGF receptors 1 and 2. It has also great affinity to VEGF 165a [37]. In retrospective analysis comparing aflibercept and ranibizumab BCVA scores did not statistically diverge. The only one variation were anatomic results measured by optical coherence tomography (OCT), which were better among patients who received aflibercept [38].

The Comparison of AMD Treatments Trials (CATT) began in 2008 and was designed to compare the anti-VEGF drugs Avastin and Lucentis. VEGF is important in the growth and development of new blood vessels in normal and cancerous tissues. Avastin (bevacizumab) was approved by the Food and Drug Administration in 2004 for the treatment of metastatic colon cancer. Other drugs were later developed specifically to target blood vessels in the retina, with Lucentis (ranibizumab) coming to the market in 2006 and Eylea (aflibercept) in 2011. For treating AMD, the drugs are injected into the eye. Before Lucentis was available, many ophthalmologists began treating the disease with Avastin, which appeared to have similar benefits, at least in the short-term.

Scientists at the National Eye Institute (NEI), part of the National Institutes of Health, report that tiny tube-like protrusions called primary cilia on cells of the retinal pigment epithelium (RPE)—a layer of cells in the back of the eye—are essential for the survival of the retina’s

light-sensing photoreceptors. The discovery has advanced efforts to make stem cell-derived RPE for transplantation into patients with geographic atrophy, otherwise known as dry age-related macular degeneration (AMD), a leading cause of blindness in the U.S. The study appears in the January 2 Cell Reports.

“We now have a better idea about how to generate and replace RPE cells, which appear to be among the first type of cells to stop working properly in AMD,” said the study’s lead investigator, Kapil Bharti, Ph.D., Stadtman investigator at the NEI. Bharti is leading the development of patient stem cell-derived RPE for an AMD clinical trial set to launch in 2018. In a healthy eye, RPE cells nourish and support photoreceptors, the cells that convert light into electrical signals that travel to the brain via the optic nerve. RPE cells form a layer just behind the photoreceptors. In geographic atrophy, RPE cells die, which causes photoreceptors to degenerate, leading to vision loss.

Bharti and his colleagues are hoping to halt and reverse the progression of geographic atrophy by replacing diseased RPE with lab-made RPE. The approach involves using a patient’s blood cells to generate induced-pluripotent stem cells (iPSCs), cells capable of becoming any type of cell in the body. iPSCs are grown in the laboratory and then coaxed into becoming RPE for surgical implantation.(41)

Eating a healthy diet and getting exercise have been shown in earlier studies to protect against AMD, a leading cause of vision loss among people age 50 and older. Findings from this latest study, conducted by a team of investigators at the University of Wisconsin-Madison, suggest that genetic and lifestyle factors may contribute to AMD in a synergistic way. The findings were published online in the journal Ophthalmology.

Conclusion:

National Eye Institute looks ahead between 2010 and 2050, the estimated number of people with AMD will more than double from 2,1 million to 5,4 million.

Age-related macular degeneration is a disorder with still no - entirely discovered pathogenesis. Researchers all over the world are still searching for more modern and safer treatment. Nowadays all of available methods do not eliminate causes of that disorder and in this connection currently treatment is still symptomatic. Currently anti-VEGF factors are known as a treatment of AMD recommended to many types of this disease. Apart from every mentioned method above, nutritional therapy is also essential and it decrease the risk of progression of AMD. The diet should contain products full of vitamin C,E, beta-carotene,

zinc and copper [39]. Another surveys performed a few years later showed that also adding lutein and zeaxanthin can reduce the risk of progression for about 10 to 20 % [40].

References:

1. Fine SL, Berger JW, Maguire MG, Ho AC. Age-related macular degeneration. *The New England Journal of Medicine*. 2000; 342; 483–492.
2. Klein R, Peto T, Bird A, Vannewkirk MR. The epidemiology of age-related macular degeneration. *American Journal of Ophthalmology*. 2004; 137, 486–495.
3. Kuehn BM. Gene discovery provides clues to cause of age-related macular degeneration. *JAMA*, 2005, 293, 1841–1845.
4. Swaroop A, Chew EY, Rickman CB, Abecasis GR. Unraveling a multifactorial late-onset disease: From genetic susceptibility to disease mechanisms for age-related macular degeneration. *Annual Review of Genomics and Human Genetics*. 2009; 10; 19–43.
5. Whitmore SS, Sohn EH, Chirco KR, et al. Complement activation and choriocapillaris loss in early AMD: Implications for pathophysiology and therapy. *Progress in retinal and eye research*. 2015;0:1-29.
6. Zając-Pytrus HM, Pilecka A, Turno-Kręcicka A, Adamiec-Mroczek J, Misiuk-Hojło M. The Dry Form of Age-Related Macular Degeneration (AMD): The Current Concepts of Pathogenesis and Prospects for Treatment. *Advances in Clinical and Experimental Medicine*. 2015;24(6):1099-104
7. Green WR, Enger C. Age-related macular degeneration histopathologic studies. The 1992 Lorenz E. Zimmerman Lecture. *Ophthalmology*. 1993;100:1519–35.
8. Yannuzzi LA, Sorenson J, Spaide RF, Lipson B. Idiopathic polypoidal choroidal vasculopathy (IPCV). *Retina*. 1990;10:1–8
9. Hartnett ME, Weiter JJ, Garsd A, Jalkh AE. Classification of retinal pigment epithelial detachments associated with drusen. *Graefes Arch Clin Exp Ophthalmol*. 1992;230:11–9.
10. Poliner LS, Olk RJ, Burgess D, Gordon ME. Natural history of retinal pigment epithelial detachments in age-related macular degeneration. *Ophthalmology*. 1986;93:543–51.
11. Seddon JM, Ajani UA, Sperduto RD, Hiller R, Blair N, et al. Dietary carotenoids, vitamins A, C, and E, and advanced age-related macular degeneration. Eye Disease Case-Control Study Group. *JAMA*. 1994;272:1413–20.
12. Green WR, Key SN. 3rd Senile macular degeneration: a histopathologic study. *Transactions of the American Ophthalmology Society*. 1977;75:180–254.

13. Pennington K, DeAngelis M. Epidemiology of age-related macular degeneration (AMD): associations with cardiovascular disease phenotypes and lipid factors. *Eye and Vision*; 2016; 3: 34.
14. Gopinath B, Liew G, Kifley A, Flood V, Joachim N, et al. Dietary flavonoids and the prevalence and 15-y incidence of age-related macular degeneration. *The American Journal of Clinical Nutrition*; 2018; 108(2): 381-387
15. Nowak J, Bienias W. Age-related macular degeneration (AMD): Etiopathogenesis and therapeutic strategies. *Postępy Higieny i Medycyny Doświadczalnej*. 2007; 61: 83-94
16. No authors listed. Argon laser photocoagulation for senile macular degeneration. Results of a randomized clinical trial. *Arch Ophthalmol*. 1982; 100(6): 912-918.
17. No authors listed. Macular Photocoagulation Study Group Argon laser photocoagulation for neovascular maculopathy. Three-year results from randomized clinical trials. *Arch Ophthalmol*. 1986; 104(5): 694-701.
18. Laser photocoagulation for juxtafoveal choroidal neovascularization. Five-year results from randomized clinical trials. Macular Photocoagulation Study Group. *Archive of Ophthalmology*. 1994; 112(4): 500-9.
19. Macular Photocoagulation Study Group The influence of treatment extent on the visual acuity of eyes treated with Krypton laser for juxtafoveal choroidal neovascularization. *Archieve of Ophthalmology*. 1995; 113(2): 190-194.
20. Al-Zamil WM, Yassin SA. Recent developments in age-related macular degeneration: a review. *Clinical Interviews in Aging*. 2017; 22(12): 1313-1330.
21. Schmidt-Erfurth U, Chong V, Lowenstein A, Larsen M, Souied E, et al. Guidelines for the management of neovascular age-related macular degeneration by the European Society of Retina Specialists (EURETINA). *Jornal of Ophthalmology*, 2014; 98(9): 1144-1167.
22. Verteporfin therapy of subfoveal choroidal neovascularization in age-related macular degeneration: two-year results of a randomized clinical trial including lesions with occult with no classic choroidal neovascularization. Verteporfin in Photodynamic Therapy Report 2. *American Journal of Ophthalmology*. 2001; 131: 541-460.
23. Okada K, Kubota-Taniai M, Kitahashi M, Baba T, Mitamura Y, Yamamoto S. Changes in visual function and thickness of macula after photodynamic therapy for age-related macular degeneration. *Clinical Ophthalmology (Auckland, NZ)*. 2009; 3: 483-488.

24. WYTYCZNE LECZENIA WYSIĘKOWEJ POSTACI ZWYRODNIENIA PLAMKI ZWIĄZANEGO Z WIEKIEM. Wytyczne Polskiego Towarzystwa Okulistycznego Stan na dzień 30 września 2014 r.
25. Gragoudas ES, Adamis AP, Cunningham ET, Feinsod M, et al. Pegaptanib for Neovascular Age-Related Macular Degeneration. *New England Journal of Medicine*. 2004;351:2805-16
26. Tozer K, Roller AB, Chong LP, Sadda S, Folk JC, et al. Combination therapy for neovascular age-related macular degeneration refractory to anti-vascular endothelial growth factor agents. *Ophthalmology*. 2013; 120(10):2029-34.
27. Folkman J. Tumor angiogenesis: therapeutic implications. *New England Journal of Medicine*. 1971;285:1182-1186
28. Ruckman J, Green LS, Beeson J, et al. 2'-Fluoropyrimidine RNA-based aptamers to the 165-amino acid form of vascular endothelial growth factor (VEGF165): inhibition of receptor binding and VEGF-induced vascular permeability through interactions requiring the exon 7-encoded domain. *Journal of Biology and Chemistry*. 1998;273:20556-20567
29. Aiello LP, Pierce EA, Foley ED, et al. Suppression of retinal neovascularization in vivo by inhibition of vascular endothelial growth factor (VEGF) using soluble VEGF-receptor chimeric proteins. *Proceedings of the National Academy of Sciences of the United States of America* 1995;92:10457-10461
30. Krzystolik MG, Afshari MA, Adamis AP, et al. Prevention of experimental choroidal neovascularization with intravitreal anti-vascular endothelial growth factor antibody fragment. *Archives of Ophthalmology*. 2002;120:338-346
31. Ferrara N, Gerber HP, LeCouter J. The biology of VEGF and its receptors. *Nature Medicine*. 2003; 9(6):669-76.
32. Gaudreault J, Fei D, Rusit J, Suboc P, Shiu V. Preclinical pharmacokinetics of Ranibizumab (rhuFabV2) after a single intravitreal administration. *Investigative Ophthalmology and Visual Science*. 2005; 46(2):726-33
33. Rosenfeld PJ, Shapiro H, Tuomi L, Webster M, Elledge J, et al. Characteristics of patients losing vision after 2 years of monthly dosing in the phase III ranibizumab clinical trials. *Ophthalmology*. 2011; 118(3):523-30.
34. Cilley JC, Barfi K, Benson AB, III, et al. Bevacizumab in the treatment of colorectal cancer. *Expert Opinion on Biological Therapy*. 2007;7:739-49
35. Kodjikian L, Decullier E, Souied EH, Girmens JF, Durand EE, et al. Bevacizumab and ranibizumab for neovascular age-related macular degeneration: an updated meta-analysis

of randomised clinical trials. *Graefes`Archieve for Clinical and Experimental Ophthalmology*. 2014; 252(10): 1529–1537.

36. Motarjemizadeh Q, Aidenloo NS, Abbaszadeh M, Sadrinia V. Intravitreal Bevacizumab with or without Triamcinolone for Wet Age-related Macular Degeneration: Twelve-month Results of a Prospective, Randomized Investigation. *Middle East African Journal of Ophthalmology*. 2018;25(1):1-7.

37. Reid CA, Nettesheim ER, Connor TB, Lipinski DM. Development of an inducible anti-VEGF rAAV gene therapy strategy for the treatment of wet AMD. *Scientific Reports* 2018(8); 11763.

38. Providência J, Rodrigues TM, Oliveira M, et al. Real-World Results of Aflibercept versus Ranibizumab for the Treatment of Exudative AMD Using a Fixed Regimen. *BioMed Research International*. 2018; Article ID 9276580; 7.

39. A Randomized, Placebo-Controlled, Clinical Trial of High-Dose Supplementation With Vitamins C and E, Beta Carotene, and Zinc for Age-Related Macular Degeneration and Vision Loss AREDS Report No. 8 Age-Related Eye Disease Study Research Group. *Archieve of Ophthalmology*. 2001;119(10):1417-36.

40. Chew E, Clemons T, SanGiovanni JP, Dais R, Domalpally A, et al. The Age-Related Eye Disease Study 2 (AREDS2): Study Design and Baseline Characteristics (AREDS2 Report Number 1). *Ophthalmology*. 2012; 119(11): 2282–2289.

41. May-Simera, Helen Louise et al. “Primary Cilium Mediated Retinal Pigment Epithelium Maturation is Retarded in Ciliopathy Patient Cells”. *Cell Reports*. Published online January 2, 2018.